EMERSE: an easy-to-use, self-service search engine and chart review tool for EHR notes

November 8, 2023



Twitter: @projectEMERSE

Web: project-emerse.org

Email: hanauer@umich.edu

emerse-team@umich.edu

David Hanauer, MD, MS

Dept of Learning Health Sciences

University of Michigan

http://project-emerse.org/presentations.html

If you're thinking of taking notes or want to visit links



these slides can be found at:

this link will be on most slides



Disclosures

Funding: NIH (NCI-ITCR, NCATS-CTSA);

PCORI

Royalties: EMERSE "Synonyms" (used for

query expansion) which the U of Michigan

licenses

Disclosures

Free for academic use within EMERSE



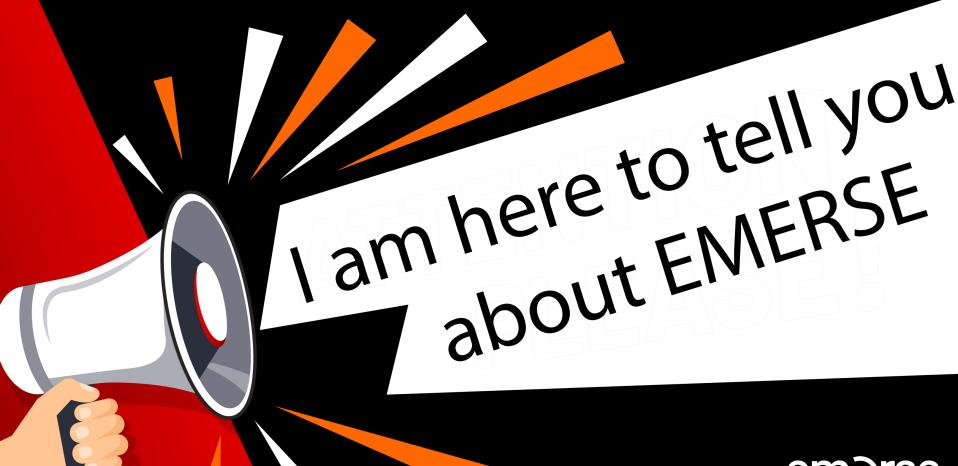



2021 study out of UC Irvine: Design, Implementation, and Usability of the Electronic Medical Record Search Engine (EMERSE) Tool https://escholarship.org/uc/item/44p23878

"Users unanimously responded that they would recommend the system to others, and...for a tool they found so useful, they believed that far too few people both within and outside of their network knew about the tool's existence."

Unstructured vs Structured Data

EMERSE is for this	not this	
Unstructured Data (free-text)	Structured Data	
Mrs. Jones is a 56 year old female with a history of HTN, hypercholesterolemia, and T2DM who comes to the clinic today with a 3 day h/o dizziness and severe headache on the left side.	WBC: Total cholesterol: Weight: AST: ALT:	5.6 182 67.4 30 52



80% of EHR data are in unstructured free-text



structured data

unstructured data/free text



Most medical centers have no selfservice tools to explore free-text data



The EMERSE solution

- A system "for the people"
- Users search the notes on their own
 - No need to wait in a queue for an analyst or a data scientist
- Easy-to-use for non-technical researchers
- Unlike with some EHRs, EMERSE can search across all notes and all patients at once



Find cohorts

EMERSE allows you to find cohorts based on things mentioned in the notes

- diseases
- drugs
- symptoms
- anything*





Find cohorts

It's perfect for finding rare things...

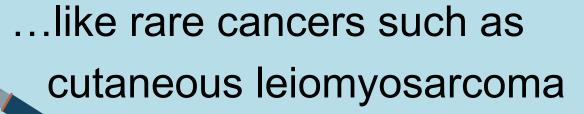

See this talk for more details:

https://vimeo.com/677482835

"Using EMERSE to Improve Research Involving Rare Cancers"

Highlight documents for chart review

Thoracocentesis confirmed the recurrence of mantle cell lymphoma. Disease restaging work-up revealed multicompartment lymphadenopathy in the neck, mediastinal, retrocrural, retroperitoneal and pelvic regions. Bone marrow was also involved. The patient was treated with a total of six cycles of rituximab, cyclophosphamide, vincristine, doxorubicin and dexamethasone (R-HyperCVAD) completed in January 2007. That treatment led to complete remission that lasted until October 2008, when the disease was found to have recurred in the left pleural space and retroperitoneum without bone marrow involvement.



Our philosophy



It's important to view the terms/concepts in the context of the original text to truly understand the clinical meaning.



Meta Mapping (1000):

1000 *^patient (Patients) [Patient or Disabled Group] Meta Mapping (702):

742 Presented (Presentation) [Idea or Concept]

742 PALPABLE (Palpable) [Qualitative Concept]

784 right Breast mass (Lump in right breast) [Finding] Meta Mapping (1000):

1000 Clinical Laboratory (Clinical Laboratory Services) [Health Care Activity]

Meta Mapping (1000):

1000 Clinical Laboratory (Laboratories, Clinical) [Health Care Meta Mapping (1000): Related Organization.Manufactured Object1

Meta Mapping (947):

947 Mammography finding [Finding]

Meta Mapping (743):

715 CARCINOMA OF BREAST (Breast Carcinoma) [Neoplastic Process]

Meta Mapping (1000):

1000 *^patient (Patients) [Patient or Disabled Group] Meta Mapping (1000):

1000 LUMPECTOMY (Lumpectomy of breast) [Therapeutic or Preventive Procedure)

Meta Mapping (1000):

1000 SENTINEL LYMPH NODE BIOPSY (Sentinel Lymph Node 760 DIAGNOSIS (Diagnosis) [Diagnostic Procedure] Biopsy) [Diagnostic Procedure]

Meta Mapping (745):

806 Frozen Section (Frozen Sections) [Tissue]

593 Tumour (Neoplasms) [Neoplastic Process] Meta Mapping (745):

806 Frozen Section (Frozen Sections) [Tissue]

593 Tumor (Tumor tissue sample) [Tissue] Meta Mapping (745):

806 Frozen Section (Frozen Sections) [Tissue]

593 Tumor (Specimen Source Codes - tumor) [Intellectual Product]

Meta Mapping (745):

806 Frozen Section (Frozen Sections) [Tissue]

593 Tumor (Tumor Mass) [Finding]

Meta Mapping (745): 806 Frozen Section (Cryoultramicrotomy) [Laboratory Procedure]

593 Tumour (Neoplasms) [Neoplastic Process]

Meta Mapping (745):

806 Frozen Section (Cryoultramicrotomy) [Laboratory Procedure]

593 Tumor (Tumor tissue sample) [Tissue]

Meta Mapping (745):

806 Frozen Section (Cryoultramicrotomy) [Laboratory

593 Tumor (Specimen Source Codes - tumor) [Intellectual Product]

Meta Mapping (745):

806 Frozen Section (Cryoultramicrotomy) [Laboratory Procedure]

593 Tumor (Tumor Mass) [Finding]

Meta Mapping (1000):

1000 Sentinel node (Sentinel node (disorder)) [Disease or Syndromel

Meta Mapping (1000):

1000 Sentinel Node (Sentinel Lymph Node) [Body Part, Organ, or Organ Component]

1000 Revealed [Qualitative Concept]

Meta Mapping (1000):

1000 Granulomatous Inflammation (Granulomatous inflammation) [Pathologic Function]

Meta Mapping (1000):

1000 Gross examination (Sample macroscopy) [Laboratory Procedure]

Meta Mapping (1000):

1000 confirmed (Confirmed by) [Qualitative Concept] Meta Mapping (1000):

1000 Confirmed (Confirmation) [Finding]

Meta Mapping (696):

593 Tuberculous (Tuberculosis) [Disease or Syndrome] 593 MASTITIS (Mastitis) [Disease or Syndrome]

Meta Mapping (696):

760 DIAGNOSIS (Diagnosis) [Diagnostic Procedure] 593 Tuberculous (Tuberculosis) [Disease or Syndrome]

593 Mastitis (Inflammatory disorder of breast) [Disease or Syndromel

Meta Mapping (696):

760 DIAGNOSIS (Diagnosis) [Diagnostic Procedure]

593 Tuberculous (Tuberculosis) [Disease or Syndrome] 593 Mastitis (Inflammation of non-human mammary gland)

[Disease or Syndrome] Meta Mapping (696):

593 Tuberculous (Tuberculosis) [Disease or Syndrome]

760 Diagnosis (Disease) [Disease or Syndrome]

593 MASTITIS (Mastitis) [Disease or Syndrome]

Meta Mapping (696):

760 Diagnosis (Disease) [Disease or Syndrome]

593 Tuberculous (Tuberculosis) [Disease or Syndrome] 593 Mastitis (Inflammatory disorder of breast) [Disease or

Syndrome] Meta Mapping (696):

760 Diagnosis (Disease) [Disease or Syndrome]

593 Tuberculous (Tuberculosis) [Disease or Syndrome] 593 Mastitis (Inflammation of non-human mammary gland) [Disease or Syndrome]

Meta Mapping (696):

760 DIAGNOSIS (Diagnosis Code) [Intellectual Product]

593 Tuberculous (Tuberculosis) [Disease or Syndrome]

593 MASTITIS (Mastitis) [Disease or Syndrome]

Meta Mapping (696):

760 DIAGNOSIS (Diagnosis Code) [Intellectual Product] 593 Tuberculous (Tuberculosis) [Disease or Syndrome]

593 Mastitis (Inflammatory disorder of breast) [Disease or Syndrome]

Meta Mapping (696):

760 DIAGNOSIS (Diagnosis Code) [Intellectual Product]

593 Tuberculous (Tuberculosis) [Disease or Syndrome]

593 Mastitis (Inflammation of non-human mammary gland) 753 therapy (therapeutic aspects) [Functional Concept] [Disease or Syndrome]

Meta Mapping (696):

760 diagnosis (diagnosis aspect) [Functional Concept] 593 Tuberculous (Tuberculosis) [Disease or Syndrome]

593 MASTITIS (Mastitis) [Disease or Syndrome]

Meta Mapping (696): 760 diagnosis (diagnosis aspect) [Functional Concept]

593 Tuberculous (Tuberculosis) [Disease or Syndrome] 593 Mastitis (Inflammatory disorder of breast) [Disease or

Meta Mapping (696):

Syndromel

760 diagnosis (diagnosis aspect) [Functional Concept]

593 Tuberculous (Tuberculosis) [Disease or Syndrome] 593 Mastitis (Inflammation of non-human mammary gland) Meta Mapping (1000):

[Disease or Syndrome] Meta Mapping (696):

760 DIAGNOSIS (Diagnosis Study) [Research Activity]

593 Tuberculous (Tuberculosis) [Disease or Syndrome] 593 MASTITIS (Mastitis) [Disease or Syndrome]

Meta Mapping (696):

760 DIAGNOSIS (Diagnosis Study) [Research Activity]

593 Tuberculous (Tuberculosis) [Disease or Syndrome] 593 Mastitis (Inflammatory disorder of breast) [Disease or

Syndrome] Meta Mapping (696):

760 DIAGNOSIS (Diagnosis Study) [Research Activity]

593 Tuberculous (Tuberculosis) [Disease or Syndrome]

593 Mastitis (Inflammation of non-human mammary gland) [Disease or Syndrome]

Meta Mapping (696):

760 Diagnosis (Date of diagnosis) [Temporal Concept] 593 Tuberculous (Tuberculosis) [Disease or Syndrome]

593 MASTITIS (Mastitis) [Disease or Syndrome]

Meta Mapping (696):

760 Diagnosis (Date of diagnosis) [Temporal Concept] 593 Tuberculous (Tuberculosis) [Disease or Syndrome]

593 Mastitis (Inflammatory disorder of breast) [Disease or

Syndrome]

Meta Mapping (696):

760 Diagnosis (Date of diagnosis) [Temporal Concept]

593 Tuberculous (Tuberculosis) [Disease or Syndrome]

593 Mastitis (Inflammation of non-human mammary gland) [Disease or Syndrome]

Meta Mapping (1000):

Meta Mapping (719):

1000 *^patient (Patients) [Patient or Disabled Group] Meta Mapping (1000):

1000 RECEIVED (Receive) [Qualitative Concept]

753 TUBERCULOSIS (Tuberculosis) [Disease or Syndrome]

623 Six months [Temporal Concept]

Meta Mapping (719):

753 TUBERCULOSIS (Tuberculosis) [Disease or Syndrome]

753 Therapy (Therapeutic procedure) [Therapeutic or Preventive Procedure

623 Six months [Temporal Concept]

Meta Mapping (719):

753 TUBERCULOSIS (Tuberculosis) [Disease or Syndrome] 753 Therapy (Therapy Object (animal model)) [Finding]

623 Six months [Temporal Concept]

Meta Mapping (1000):

1000 side effects (aspects of adverse effects) [Functional Concept]

1000 N side effects (Adverse event) [Pathologic Function] Meta Mapping (1000):

1000 N Side effects (Adverse effects) [Pathologic Function]

Meta Mapping (888): 694 Further [Spatial Concept]

861 N Complications (Complication) [Pathologic Function]

Meta Mapping (888):

694 Further [Spatial Concept] 861 complications (Complication Aspects) [Functional Concept]



MetaMap output

Location_Start	Location_End	Semantic	Entity
28	63	problem	a palpable mass of the right breast
51	63	bodyloc	right breast
130	136	bodyloc	breast
130	146	problem	breast carcinoma
170	180	treatment	lumpectomy
185	211	test	sentinel lymph node biopsy
213	240	treatment	Frozen section of the tumor
249	262	bodyloc	sentinel node
273	299	problem	granulomatous inflammation
308	325	test	gross examination
353	373	problem	tuberculous mastitis
396	421	treatment	anti-tuberculosis therapy
426	436	temporal	six months
442	444	negation	no
445	457	problem	side effects
461	486	problem	any further complications



CASE PRESENTATION

The patient presented with a palpable mass of the right breast with clinical, laboratory and mammographic findings indicative of breast carcinoma. The patient underwent lumpectomy and sentinel lymph node biopsy. Frozen section of the tumor and the sentinel node revealed "granulomatous inflammation", while gross examination confirmed the diagnosis of tuberculous mastitis. The patient received anti-tuberculosis therapy for six months with no side effects or any further complications.

https://jmedicalcasereports.biomedcentral.com/articles/10.1186/1752-1947-2-34





EMERSE is =fast

Query to identify all patients with the following	Reporting DB time (s)	EMERSE time (s)	EMERSE advantage
cavernous hemangioma	14,652	2	7,320x
gray platelet syndrome	14,940	2	7,470x
inferior lingular segment of the left upper lobe	17,784	9	1,980x

...enabling real-time querying



Synonyms

- Used for query expansions
- User-controlled
- Multiple datasets can be included
- EMERSE Synonyms
 - acronyms, abbreviations, professional/consumer terms, misspellings, trade/generic drug names, species, chemo regimens, phrase variations, malapropisms, idioms, neologisms, organizations, companies, & more
 - 1.9 million unique entries (~85% not within UMLS)



Typical workflow

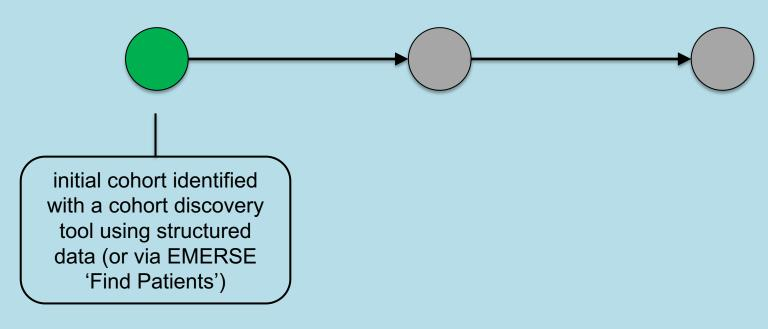

Cohort discovery tools: i2b2/ENACT, Leaf, etc.



Typical workflow

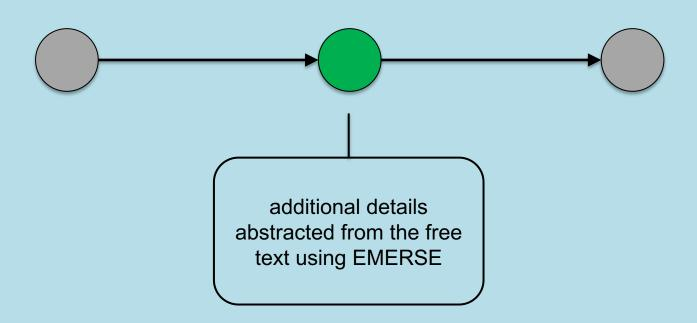



Typical workflow

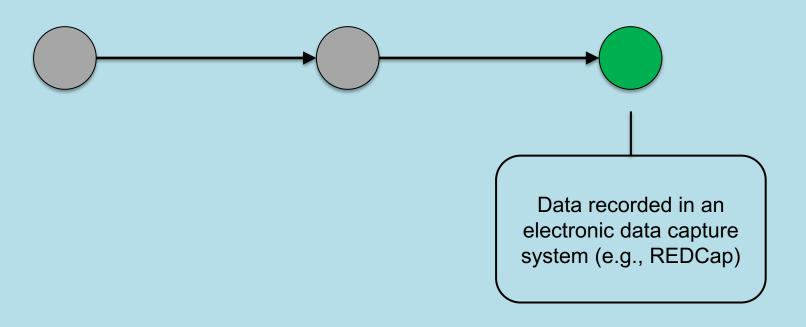



Publications using EMERSE

605

papers and abstracts



Full list at:

http://project-emerse.org/publications.html



Where is EMERSE?

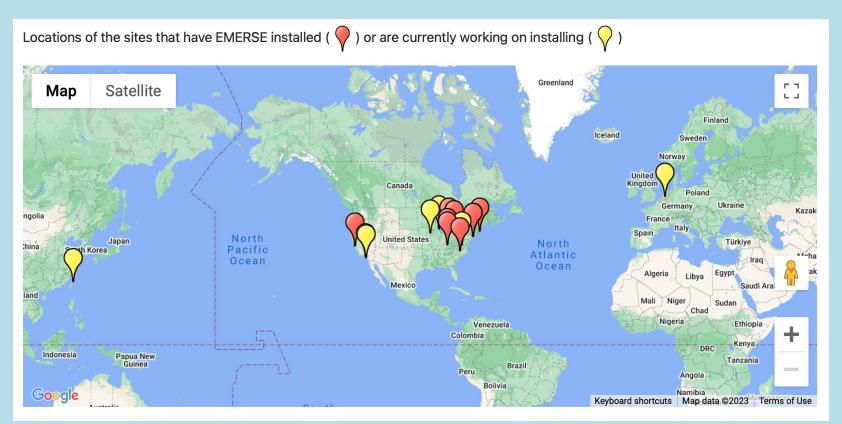

Where is EMERSE?

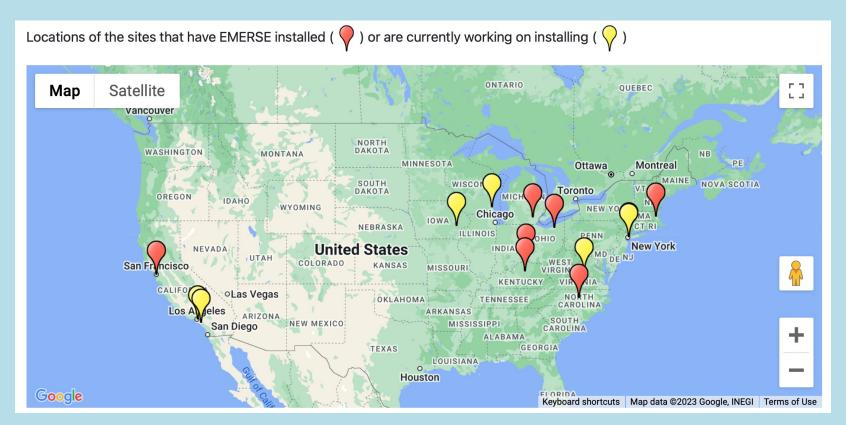



EMERSE Research Informatics Network



real-time, secure cross-site queries



EMERSE Research Informatics Network

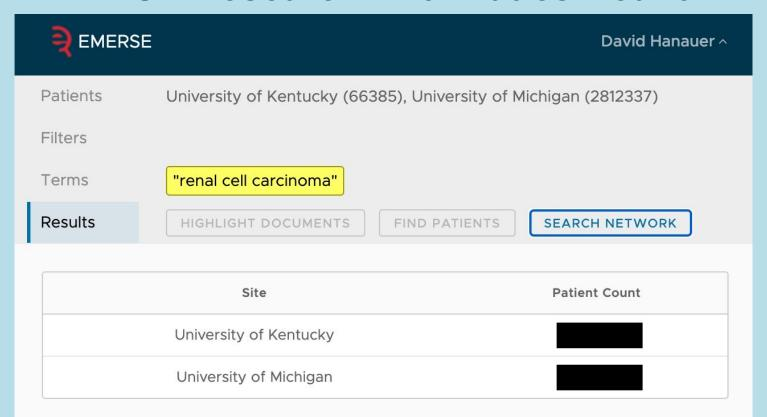



The future...

Incorporation of NLP features

- negation
- uncertainty
- subject (patient vs other)

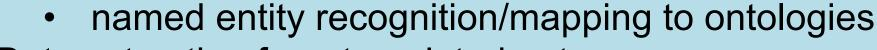

Data extraction from templated notes

(?) Integration with ChatGPT or similar tools

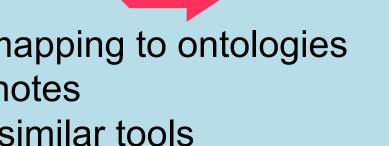

Ultrasonography displayed an inhomogeneous hypoechoic nodule measuring 20mm*17mm (Figure1). Biopsy examination of the lesion revealed scirrhous carcinoma. A chest computed tomography (CT) scan for metastases showed abnormal shadows in both upper lung fields. The patient was then referred to our department for definitive workup and treatment. She had no history of cough, sputum, or dyspnea. Our patient had no history of tobacco smoking and no exposure to any dusts associated with a high risk of lung damage. Her past history and family history were unremarkable. A chest X-ray showed slight peripheral infiltration shadows in both upper and middle lung fields (Figure 2). A chest CT scan showed patchy peripheral ground-glass opacities and thickened interlobular septa in both upper lung fields (Figure 3A). A peripheral blood cell count and serum and biochemical tests were normal. Autoantibody and vasculitis screening was negative. Testing for human immunodeficiency virus infection was negative. Serum carcinoembryonic antigen (CEA) and carbohydrate antigen 153 (CA15-3) were in the normal ranges (1.1ng/mL and 12.5U/mL, respectively), but granulocyte-macrophage colony-stimulating factor (GM-CSF) autoantibody was elevated (29.57?g/mL). Pulmonary function testing revealed normal lung volumes and diffusing capacity. Flexible fiberscopic bronchoscopy was then performed. The retrieved bronchoalveolar lavage fluid (BALF) was transparent; it did not have a milky appearance. However, BALF cytology showed alveolar macrophages with granular materials that stained positively with periodic acid-Schiff (PAS). Histological findings of a transbronchial lung biopsy specimen showed the alveolar spaces to be filled with PAS-positive granular materials (Figure 4). As a result, this patient was diagnosed as having PAP.

From our NLP proof-of-concept system









Twitter: @projectEMERSE

publications software releases announcements webinars



Interested in EMERSE?

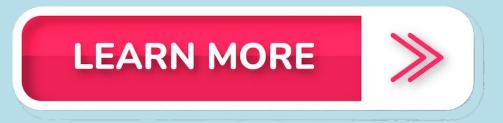

Contact us to schedule a time with your team for:

- Discussions about research strategies
- Training
- Live demonstrations



EMERSE-team@umich.edu



Lisa Ferguson
David Hanauer
Kellen McClain
Guan Wang

